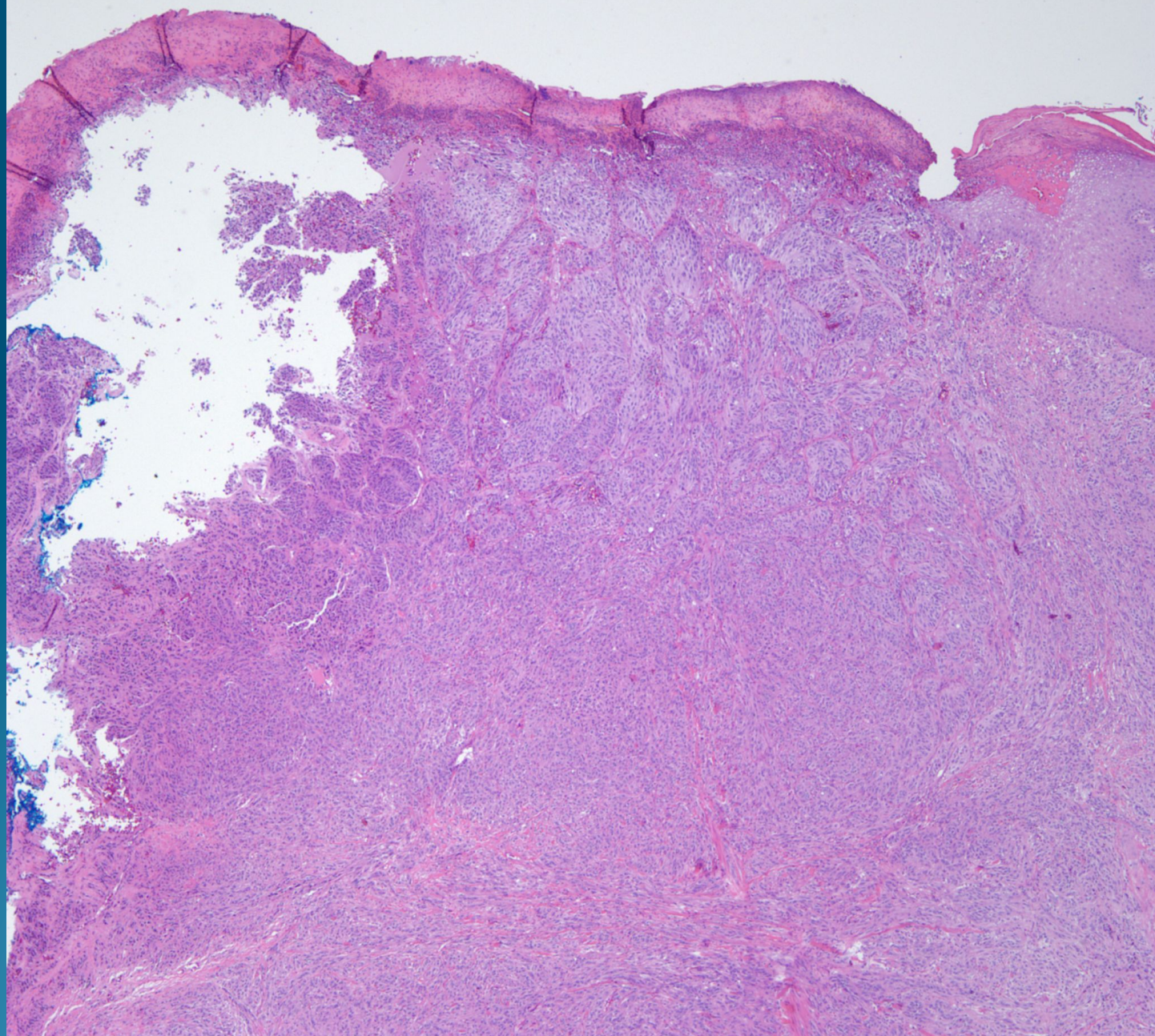
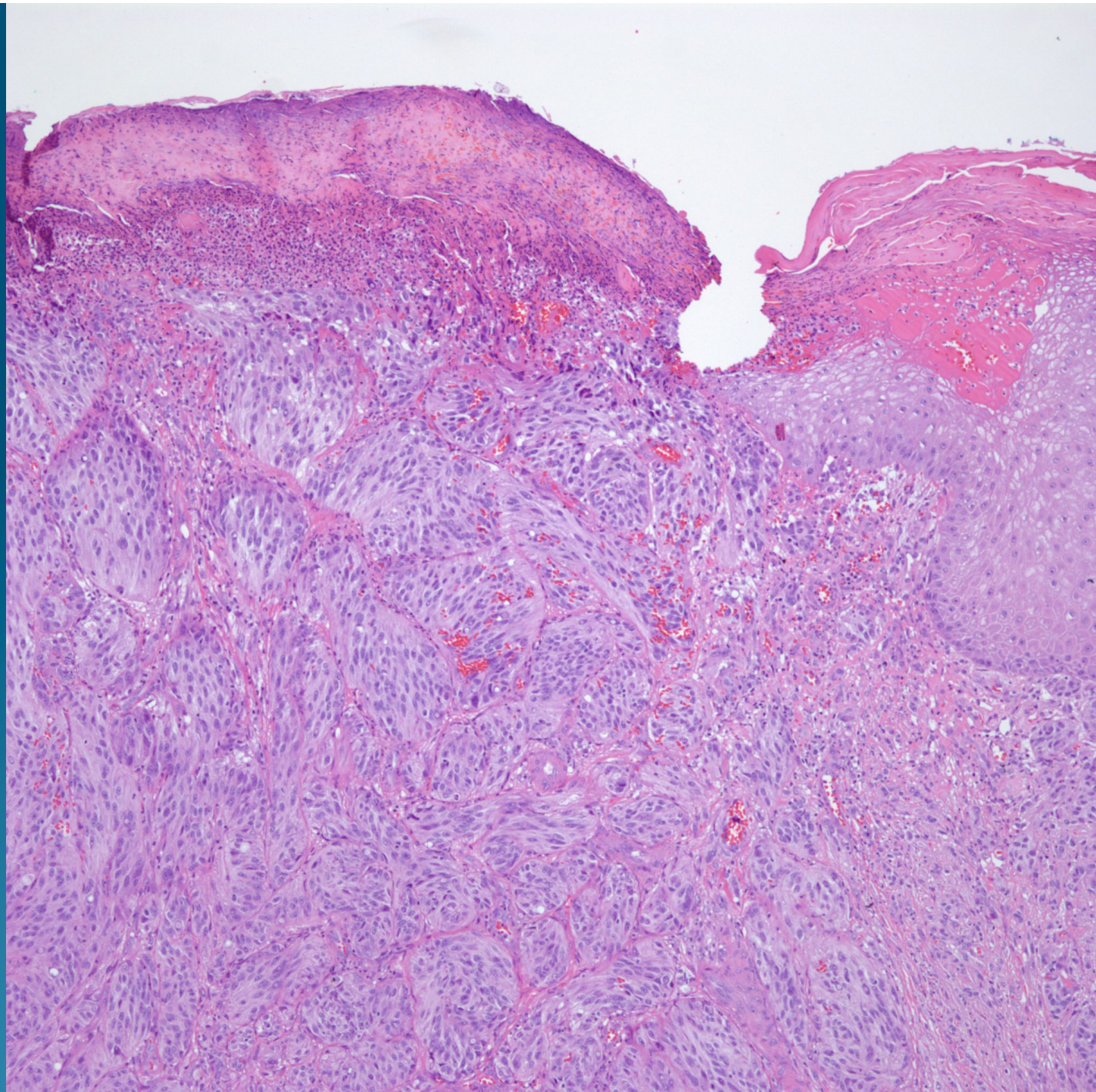
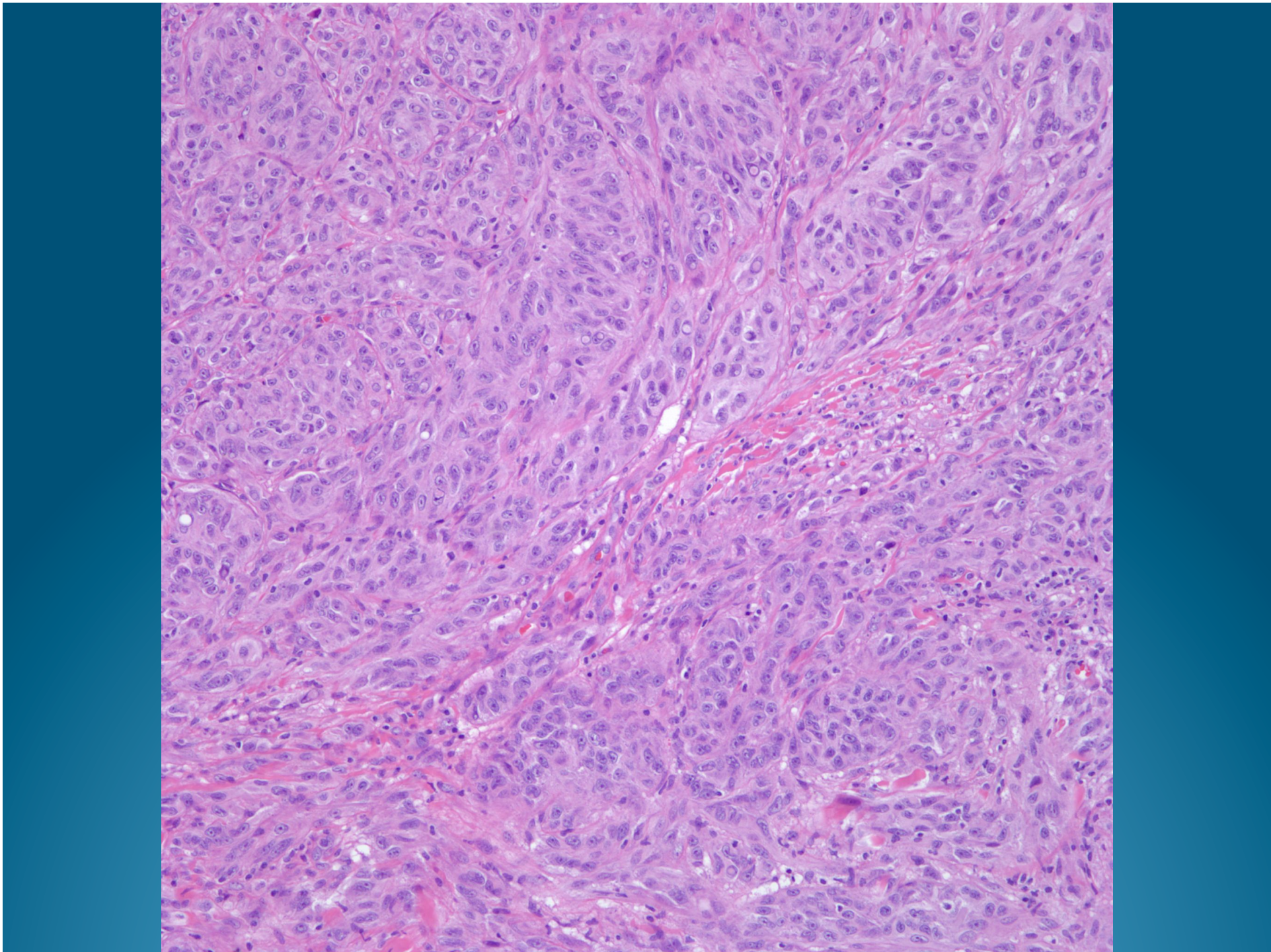
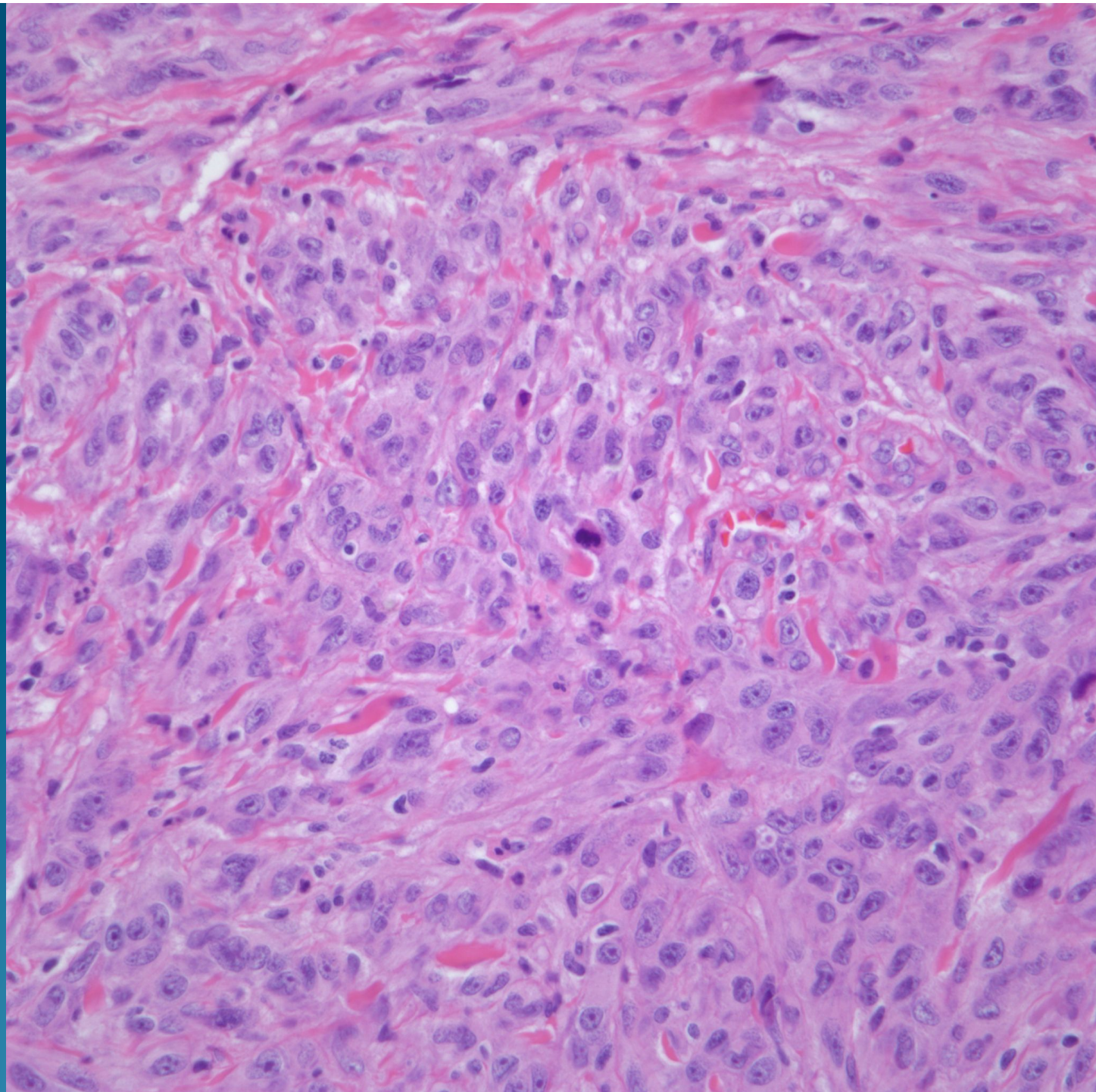
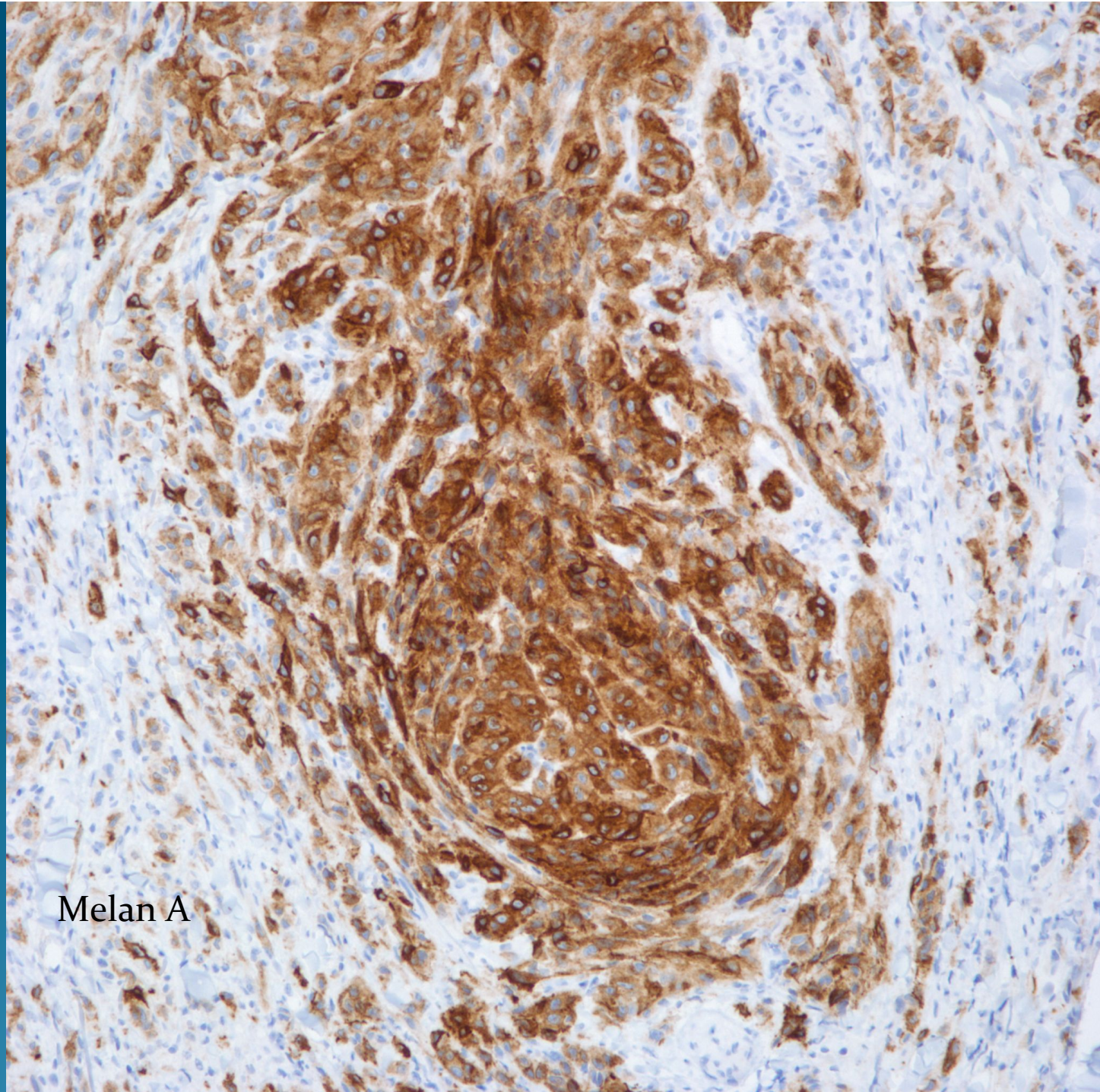












Melan A

Amelanotic Malignant Melanoma

Junctional Nests

Tumor
In theques
And sheets

Absent
Melanin
pigment

Atypical
Mitotic
figures

